

ISSN (P) : 2589-9120 / (O) : 2589-9139 PubMed-National Library of Medicine - ID: 101773527

International Journal of Medical Science and Applied Research (IJMSAR)

Available Online at: https://www.ijmsar.com Volume – 5, Issue – 4, August – 2022, Page No. : 18 – 22

Case Report on Hereditary Lymphedema Associated Pleural Effusion

¹Jennet P, ²Dr. Joise P

¹Pharm D, Department of pharmacy practice, National College of pharmacy, Manassery, Mukkam, Kozhikode, Kerala,

India

²Clinical Specialist, Believers church medical college hospital, Kuttapuzha, Tiruvalla, Kerala, India

Citation of this Article: Jennet P, Dr. Joise P, "Case Report on Hereditary Lymphedema Associated Pleural Effusion," IJMSAR – August – 2022, Vol. – 5, Issue - 4, Page No. 18-22.

Copyright: © 2022, Jennet P, et al. This is an open access journal and article distributed under the terms of the creative commons attribution noncommercial License. This allows others to remix, tweak, and build upon the work non commercially, as long as appropriate credit is given and the new creations are licensed under the identical terms.

Corresponding Author: Jennet P, Pharm D, Department of Pharmacy Practice, National College of Pharmacy, Manassery, Mukkam, Kozhikode, Kerala, India

Type of Publication: A Case Report

Conflicts of Interest: Nil

Abstract

According to the National organization for disorder (NORD) defines Hereditary rare lymphedema as a genetic developmental disorder affecting the lymphatic system. Lymphatic system, commonly consist of vessels, ducts and nodes that distribute a protein -rich fluid called lymph. In lymphedema patients, the entire lymphatic system is disrupted, making a fluid buildup in the subcutaneous tissue resulting in swelling. It can affects limbs, legs as well as any parts of the body. Here in we report a case of Hereditary lymphedema with complaints of swelling in face as well as bilateral lower limbs along with scrotal oedema. Surprisingly, there is significant family history of consanguinity in his parents and first degree relatives.

Introduction

Hereditary lymphedema primary or lymphedema is a chronic disease characterized by abnormalities in the lymphatic system affecting the especially upper extremities or lower or both¹.Hereditary lymphedema can be classified into three types mainly congenital hereditary lymphedema or Milroy disease ; lymphedema precox or mei-ge's disease, which occurs at puberty and lymphedema tarda^{2,3}.In congenital lymphedema, swelling occurs in unilateral lower extremities. Oedema of multiple limbs ,genitalia as well as face can also be observed.¹Lymphedema precox may be defined as lymphedema typically occurs after 35 years of age². Here, swelling usually confined to foot and calf in majority of the patients².Secondary lymphedema occurs as result of any obstruction in the lymphatic pathways, trauma, inflammation, neoplastic disruption

Keywords

Hereditary Lymphedema, NORD, pleural effusion

Dr. Divyabharathi Selvam, et al. International Journal of Medical Science and Applied Research (IJMSAR)

surgery and is more common than primary or form².Prevalence describes 1 in 6,000 individual with general population and therefore, is rare³. The pathogenesis may be more likely to be consequence of poorly functioning lymphatic system with accumulation of protein and cellular metabolites such molecular protein and hyaluronian leads to as increased interstitial hydraulic pressure.Chronic lymphedema associated with increase in fibroblasts, adipocytes and keratinocytes in the edematous tissues ,ultimately leads to subcutaneous fibrosis⁶.Complication associated with type 1 lymphedema include papillomatosis, urethral abnormalities and hydrocele (development of fluid filled sac along with spermatic cord of the scrotum in males.Type ii lymphedema (meige disease) ,some with yellow nails.In patient present some cases, symptoms may improve overtime. However obesity makes it difficult to manage the lymphedema and therefore, isproblematic. Affected individuals are more prone to develop infections such as lymphangitis affecting lymphatic system, cellulitis etc. They present with fever spikes, chills even headache. If left untreated, leads to bacteremia, ulceration and finally tissue damage.Diagnosis is confirmed by various imaging tests such as ultrasound ,lymphoscintigraphy, ultrasound and Magnetic resonance imaging.MRI is commonly used to detect hereditary lymphedema. One of the classic features of lymphedema distinguished from other extremities is stemmer sign which is inability to pinch the skin of the dorsum of the foot or hand.

Case Report

65 year old male patient, with medical history of lymphedema was admitted to a teritiary care

hospital with complaints of breathlessness MMRC-3 with gradual onset, progressive orthopnea(+).He was presented with scrotal oedema, swelling in face as well as bilateral lower limbs. At the age of 15 year, the patient was diagnosed with hereditary lymphedema. His son told the patient neither took any medications nor any supportive measures in alleviating the symptoms associated with lymphedema, unless any hospitalization needed. Surprisingly, there is significant family history of consanguinity in his parents and first degree relatives. Physical examination showed bilateral upper and lower oedema, facial and scrotal oedema. Complete blood count, blood sugar level, renal function test, serum electrolytes .serum albumin,serum globulin albumin/Globulin ratio(A/G ratio) were normal during the course of illness. Mantourx test were negative. Arterial blood gas(ABG) ,ECG, USG-Abdomen, ECHO, CT-Thorax were done. ABG were done in alternative days, showed type 2 respiratory failure. Chest Roentgenography showed right blunting of costophrenic angle & bilateral infiltration. Thoracentesis was done in which 150 ml of pleural fluid aspirated which was straw in colour revealed transudative pleural effusion. Pleural fluid analysis showed turbid blood stained, rich in LDH. In addition, pleural fluid culture & sensitivity was performed & revealed sterile after 48 hrs of incubation. USG-Abdomen and pelvis showed bilateral mild to moderate pleural effusion. Moreover, fatty changes in liver was found. CECT -Thorax revealed moderate right pleural effusion with encystment in the upper coastal pleura noted causing complete atelectasis of the right lower lobe and posterior segment of the right upper lobe.

Dr. Divyabharathi Selvam, et al. International Journal of Medical Science and Applied Research (IJMSAR)

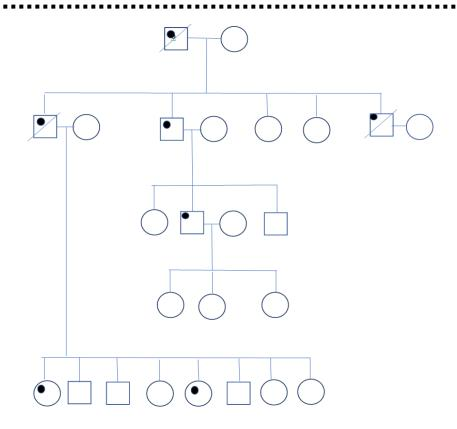

Figure 1: Patient's Family Tree is Consistent with Autosomal Dominant Inheritance of Hereditary Lymphedema.

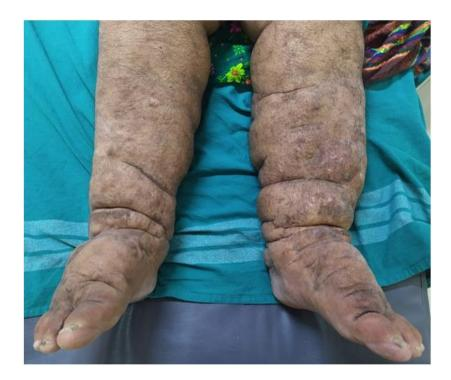

Figure 2: this picture depicts bilateral leg edema, which is the classic feature of hereditary lymph edema

Page 2 (



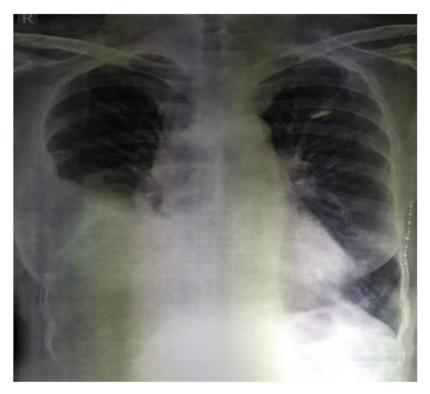

Figure 3: Chest Roentgenography of the Patient Demonstrating the Right Moderate Pleural Effusion

Discussion

Hereditary lymphedema, a form of primary lymphedema, is a chronic illness in which lymphatic vessels fails to transport lymphatic fluid, resulting in swelling of the extremities⁷. The patient had a nonpitting edema for last 50 years. Non pitting edema is the main characteristic feature of lymphedema. The patient was evaluated for cellulitis and septicemia. In addition, there were no blistering or breaks in the skin. Since the patient diagnosed with moderate right pleural effusion ,heart failure and liver disease was also ruled out. The tuberculosis were excluded after the proper laboratory testing. Patient was advised not to use tourniquet in affected limbs. Meticulous skin as well as nail care is necessary and advised to use skin moisturizer. This helps to control further skin infections. If not properly treated, leads to lack of

ultimate drug found beneficial for lymphedema⁷.Patient was advised for cardiac consultation to rule out pulmonary edema, CCF since D-Dimer was elevated and started LMW heparin for 5 days, T.rivaroxaban 20mg for 2 weeks. Furthermore, dermatology consultation was also advised. The treatment for lymphedema remains unclear ,with a goal of controlling symptoms rather than a cure⁸ .Preventative measures advised for patient include massage therapy, not to use elastic bandages or stockings. Bilateral mild to moderate pleural effusion made this patient needed for hospitalization with symptom of breathlessness. Pleural fluid analysis and proper physiotherapy can alleviate symptoms in patient with pleural effusion.

focusing on daily activities. Bitterly, there is no

Dr. Divyabharathi Selvam, et al. International Journal of Medical Science and Applied Research (IJMSAR)

Conclusion

Hereditary lymphedema is rare, longstanding condition affecting the lymphatic system. The development of pleural effusion is remarkable in these patients. Long term complication associated with hereditary lymphedema decreases the quality of life and persistence of well-being. So, this case report provides important insights into a rare disease and also educating the healthcare professionals . Hence , large follow up is necessary for the prevention of complications.

References

- https://www.cancer.gov/about-cancer/ treatment/ side - effects/lymphedema/lymphedema-hp-pdq.
- Rockson SG. Lymphedema. The American journal of medicine. 2001 Mar 1;110(4):288-95.
- Kostrzewski MS. National organization of rare disorders (NORD) web site. Journal of Consumer Health on the Internet. 2006 Apr 19;10(1):77-87.
- Leonid Feldman MD, Kleiner-Baumgarten A, Maislos M. Large Pericardial and Pleural Effusions Associated with Familial Lymphedema.
- Jones GE, Mansour S. An approach to familial lymphoedema. Clinical Medicine. 2017 Dec;17(6):552.
- WalthaM M. 27• Lymphoedema–Principles, Genetics and Pathophysiology. Mechanisms of Vascular.:497.
- Karkkainen MJ, Saaristo A, Jussila L, Karila KA, Lawrence EC, Pajusola K, Bueler H, Eichmann A, Kauppinen R, Kettunen MI, Ylä-Herttuala S. A model for gene therapy of human hereditary lymphedema. Proceedings of the National Academy of Sciences. 2001 Oct 23;98(22):12677-82.

 Cemal Y, Pusic A, Mehrara BJ. Preventative measures for lymphedema: separating fact from fiction. Journal of the American College of Surgeons. 2011 Oct 1;213(4):543-51